Online ISSN: 2682-2628 Print ISSN: 2682-261X



CBR

INTERNATIONAL JOURNAL OF CANCER AND BIOMEDICAL RESEARCH

https://jcbr.journals.ekb.eg Editor-in-chief Prof. Mohamed Labib Salem, PhD

Mismatch repair status in Endometrioid type of Endometrial Carcinoma: association with clinicopathological parameters

Shorouk E. Mwafy, Noha El-Anwar, Asmaa M. Eid







International Journal of Cancer & Biomedical Research (IJCBR) https://jcbr.journals.ekb.eg

IJCBR is an Int. journal published by the Egyptian Society of Cancer Research (EACR, established in 2014, http://eacr.tanta.edu.eg) and sponsored by the Egyptian Knowledge Bank (EKB: www.ekb.eg).

IJCBR has been approved by the Supreme Council of Universities, Egypt with score 7 (http://egjournal.scu.eg). The journl is cited by google scholar and registered by Publons (https://publons.com). The journal has recently been evaluated in 2020 by Nature Springer with a good standing.

Scope of IJCBR

- Drug discovery from natural and synthetic resources
- BioMedical applications of nanotehnology
- Sem cell biology and its application
- Basic and applied biotechnology
- Inflammation and autoimmune diseases
- In slico models and bioinformatics
- In vitro and In vivo preclinical animal models
- Cellular and molecular cancer biology
- Cancer Immunology and Immunotherapy
- New methods for prediction, early detection, diagnosis prognosis and treatment of dieases.
- Immunology in health and dieases
- Anti-microbial defense mechanisms
- Cellular and molecular physhiology and pahthology of diseases

IJCBR Editor, Prof. Mohamed Labib Salem, PhD Professor of Immunology Faculty of Science, Tanta Universiy, Egypt RESEARCH ARTICLE

Mismatch repair status in Endometrioid type of Endometrial **Carcinoma: association with clinicopathological parameters**

Shorouk E. Mwafy, Noha El-Anwar, Asmaa Mustafa Eid

Pathology Department, Faculty of Medicine, Tanta University, Egypt

ABSTRACT

Introduction: Endometrial carcinoma [EC], particularly the most predominant endometrioid type [EEC] is a major contributor to cancer burden globally, and its molecular classification has gained much importance recently. Aim: This study aimed to determine the immunohistochemical expression of mismatch repair proteins 'MLH1 and MSH2' in relation to clinicopathologic parameters in EEC and to characterize clinicopathologic features of mismatch repair protein (MMRP) deficient EEC. Material and Methods: The current work was carried out on 80 cases of EEC retrieved [with clinical data] from the Department of Pathology, Faculty of Medicine, Tanta University in the period from June 2018 to December 2019. H&E staining and immunohistochemical staining with MLH and MSH2 were done for each case. Results: 29 (36.3%) carcinomas showed abnormal MMRP expression (11 cases showed isolated MLH1 deficiency (37.93%), 10 cases showed isolated MSH2 deficiency (34.48%), and 8 cases (27.59) showed a combined loss of both proteins), whereas the remaining 51 (63.7%) of cases demonstrated normal MLH1/MSH2 immunoreactivity (MMRP intact). MLH1, MSH2 expression, and MMRP status were closely related to some clinicopathologic features (patient's age, histopathological tumor grade, and tumor stage) with a statistically significant relation. Conclusions: A subset of endometrioid type EC demonstrates MMRP defect; the MMRP deficient EEC often displays adverse clinicopathological parameters as poorly differentiated or undifferentiated histology, an advanced stage with young age at presentation.

Keywords: Endometrioid type endometrial cancer; mismatch repair proteins; MLH1 and MSH2

Editor-in-Chief: Prof. M.L. Salem, PhD - Article DOI: 10.21608/JCBR.2020.35282.1053

ARTICLE INFO



Article history

Received: July 10, 2020 Revised: August 3, 2020 Accepted: August 30, 2020

Correspondence to:

Shorouk Ezz Eldin Mwafy, MD Pathology Department, Faculty of Medicine, Tanta University, Egypt Tel.: +201028460400 E-mail: shoroukezzeldin@yahoo.com

INTRODUCTION

Endometrial carcinoma is the most common gynecologic malignancy in the world in which incidence is rapidly increasing (Ferlay et al, 2019). Endometrial cancer arises from the inner layer (endometrium) of the uterus that represents approximately 90% of uterine malignancies (Ritterhouse and Howitt, 2016). Endometrial carcinoma is classically classified into two types. Type I tumors, estrogen-related, characterized by endometrioid histology and favorable prognosis. On the contrary, type II tumors, estrogen–unrelated, are characterized by non-endometrioid histology and poor prognosis (Alvarez et al, 2012). Recently, the genetic and molecular basis of EC classification has gained much importance; with microsatellite instability (MSI) being a major cornerstone.

The Mismatch repair (MMR) system is a strandspecific DNA repair mechanism that functions to maintain genomic integrity by correcting base substitution as well as small insertion-deletion mismatches. Such mismatches are generated by errors during DNA replication in tandem repeats known as microsatellites. Several MMR genes are identified, but four only are of most clinical interest [MLH1, MSH2, MSH6, and PMS2] (McAlpine et al, 2018).

Tumor DNA can be classified as microsatellitestable (MSS), low-level MSI (MSI-L) and highlevel MSI (MSI-H). Mismatch repair deficiencies can result from i) an inherited cancer syndrome (e.g., Lynch syndrome), ii) acquired/somatic mutations or iii) epigenetic events e.g. methylation of one of the genes involved in mismatch DNA repair (Hegde et al, 2014). MMR

IJCBR (jcbr.journals.ekb.eg) is published by Egyptian Society of Cancer Research (eacr.tanta.edu.eg) and sponsored by the Egyptian Knowledge Bank (www.ekb.eg)

function defect has been detected in approximately 20% to 30% of endometrial cancers (McAlpine et al, 2018). Histologically, endometrial carcinoma with MSI or MMRP defect is mostly of endometrioid type (Köbel et al, 2017). Although genetic testing is important for detection of MSI, loss of expression of mismatch repair proteins MLH1, MSH2, MSH6 and PMS2 by immunohistochemistry (IHC) may be used as a surrogate marker for MSI (Hashmi et al, 2018). Detection of patients with MSI-high endometrial cancers due to germline mutations is important; as these patients are predisposed to develop a variety of other malignancies, especially colorectal carcinoma (Okoye et al, 2016). Suggested universal screening targeting the four MMR proteins (MLH1, MSH2, MSH6 and PMS2) is recommended (Goodfellow et al, 2015).

The association between MMR status and outcome in endometrial carcinoma remains unclear. The aim of the current study was to evaluate the MMRP status in relation to clinicopathological parameters in endometrioid type of endometrial carcinoma.

MATERIAL AND METHODS

This retrospective study included 80 specimens of endometrial carcinomas of endometrioid subtype. Formalin-fixed paraffin embedded blocks were collected from Pathology Department, Faculty of Medicine, Tanta University in the period from June 2018 to December 2019. For each specimen, the block best representing the tumor was selected. Detailed clinicopathological data of these patients were obtained from their medical reports. Endometrioid adenocarcinomas were subclassified into three grades (G1, G2 and G3) according to the International Federation of Gynecology and Obstetrics (FIGO) criteria (Kurman, 2014). The staging was performed based on FIGO 2009 criteria (Creasman, 2009).

Immunohistochemical staining

Sections were deparaffinized in xylene then rehydrated in a series of ethanol for 5 min each. For antigen retrieval, slides were subsequently incubated in modified citrate buffer for 40 minutes. After blocking of endogenous peroxidase activity with 3% hydrogen

peroxidase for 10 min, slides were incubated with the primary antibody for 2h at room temperature. Rabbit polyclonal antibody against MLH1 (Kit no. E17810. Spring bioscience, USA), and a rabbit polyclonal antibody against MSH2 (Kit no, E17790. Spring bioscience, USA) were used. Then, slides were washed in phosphate-buffered solution (PBS), incubated with the biotinylated secondary followed by avidin-biotinylated antibody, peroxidase complex, and finally, DAB (diaminobenzidine tetrachloride) was developed as the chromogen. The sections were counterstained with hematoxylin, dehydrated with graded ethanols and xylene and then mounted with a coverslip.

Evaluation of immunohistochemical staining

The corresponding normal tissue was considered as an internal positive control [stromal cells and infiltrating tumor lymphocytes]. Loss of MMR proteins expression was defined as the absence of nuclear staining in tumor cells (less than 10% of cells), with preservation of nuclear staining in adjacent non neoplastic cells (Shikama et al, 2016). Cases with positive IHC staining of MLH1 and MSH2 proteins were regarded as intact MMR protein (MMRP intact). Cases with negative staining of one or both MMR proteins were interpreted as MMRP deficient (Tangjitgamol et al, 2017).

Statistical analysis

Statistical analysis was performed using Statistical Package for Social Science (SPSS version 23, IBM corp., Armonk, New York, USA). Categorical variables were expressed as frequencies and percentages, whereas mean + SD was used to express continuous variables. Chi-square (X2) test was performed for comparing categorical variables. Fisher's exact test was applied when one of the expected frequencies was \leq 5. P values of < 0.05* were considered statistically significant.

RESULTS

1. Clinicopathological Characteristics

The clinical and pathologic features of the included cases are represented in Table 1. Forty-five (56.3%) of the patients aged \geq 60 years. 45 cases were moderately differentiated carcinomas [grade 2]; representing 56.3% of

cases, stage I was the predominant stage among cases (51.2%); 46 cases (57.5%) showed lymphovascular invasion, whereas myometrial invasion [more than 1/2 myometrial thickness] was reported in 41 (51.3%) of cases.

٨٥٥	<60 35 (43.7%		
Age	≥60	45 (56.3%)	
	Grade I	14 (17.5 %)	
Grade	Grade II	45(56.3 %)	
	Grade III	21(26.2 %)	
Stage	Stage I	41 (51.2%)	
	Stage II	25 (31.2%)	
	Stage III	9 (11.2 %)	
	Stage IV	5 (6.2 %)	
	<1/2	39 (48.7%)	
Myometrial invasion	>1/2	41 (51.3%)	
Lymphovascular	Positive	46 (57.5%)	
invasion	Negative	34(42.5%)	

Table 1. Clinicopathological features of the studied cases

2. Immunohistochemical results

The immunohistochemical expression of MMRP in relation to clinicopathological features of the patients in this study was illustrated in Table 2 and Figure 1.

Among 80 cases, 29 (36.3%) were considered MMRP deficient, isolated loss of MLH1 expression was detected in 11 cases (37.93%) and isolated loss of MSH2 expression was detected in 10 cases (34.48%); combined loss of MLH1/MSH2 was detected in 8 cases (27.59%).

MMRP deficient was found to be significantly associated with patients aged <60 years than the older age group (p=0.001*). MMRP deficient was also found to be significantly related with advanced FIGO stage and high tumor grade (p=0.004*, p<0.001*), respectively. No significant association was found regarding myometrial invasion and lymphovascular invasion (p=0.054 and 0.431), respectively.

DISCUSSION

Type 1 endometrial carcinoma or the so-called endometrioid type endometrial carcinoma [EEC] typically arises through the progression of a precursor lesion. DNA mismatch repair system helps to prevent tumor progression by correcting errors that occur continuously during DNA replication; and accounts for a considerable proportion of endometrial cancers (Wong et al, 2016). Microsatellite instability (MSI) is a hyper–mutable phenotype caused by defects in DNA mismatch repair due to the inactivation of one of mismatch repair genes: most importantly MLH1, MSH2, MSH6 and *PMS2* (Coppedè *et al,* 2014).

		MMRP		Total	p-value
		Negative 29 (36.25%)	Positive 51 (63.75%)	80 (100%)	
Age	<60	20 (57.1%)	15 (42.9%)	35 (100%)	0.001*
	≥60	9 (20.0%)	36 (80.0%)	45 (100%)	
Grade	Grade I	1 (7.1%)	13 (92.9%)	14 (100%)	<0.001*
	Grade II	11 (24.4%)	34 (75.6%)	45 (100%)	
	Grade III	17 (81 %)	4 (19%)	21(100%)	
Stage	Stage I	8 (19.5%)	33 (80.5%)	41(100%)	0.004*
	Stage II	11 (44%)	14 (56%)	25(100%)	
	Stage III	7(77.8%)	2 (22.2%)	9 (100%)	
	Stage IV	3(60%)	2 (40%)	5(100%)	
Myometrial invasion	<1/2:	10 (25.6%)	29 (74.4%)	39 (100%)	0.054
	>1/2:	19 (46.3%)	22 (53.7%)	41(100%)	
Lymphovascular invasion	Positive	15 (32.6%)	31 (67.4%)	46 (100%)	0.431
	Negative	14 (41.2%)	20 (58.8%)	34 (100%)	

Table 2. Expression of MMRP in relation to Clinical and pathological features of EEC cases

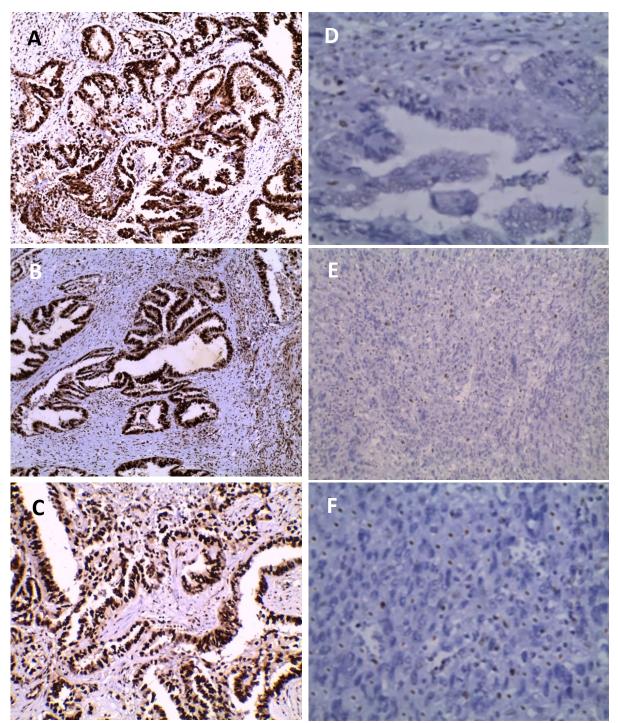

Figure 1. Immunohistochemical expression of mismatch repair proteins (MMRP) in endometroid type of endometrial carcinoma showing intact nuclear expression of (A) MLH 1 in grade I EEC(x200), (B) MSH2 in grade II EEC (x200), and (C) MLH1 in grade II EEC (x400). Loss of expression of (D) MSH2 in grade II EEC (x400), (E) MLH1 in grade III (x200) and (F) MLH1 in grade III (x400).

A possible potential genetic background is the argued phenomena of genetic instability. Genetic instability is thought to be a stamp of some human malignancies (Rajagopalan *et al*, 2003). Lack of genetic stability occurs frequently in many types of cancers, including endometrial carcinoma and colorectal carcinoma (Black *et al*, 2006).

Tumor microenvironment suppresses DNA repair pathways to help genomic instability and encourage tumor proliferation and survival (Tian *et al*, 2015). In colorectal carcinoma, MSI may be associated with lower stages despite poor differentiation (Perea *et al*, 2014).

MSI is corresponding to the loss of immunohistochemistry (IHC) staining of one of the mismatch repair genes; most frequently MSH2 and MLH1 (De la Chapelle and Hampel, 2010). Genetic analysis of MSI status is expensive and requires long turnout time and specialized laboratories. Therefore, recently, it cannot be performed routinely on various carcinomas. Immunohistochemical analysis of MLH1 and MSH2 protein expression representing a rapid, easier, less costly, as well as sensitive and specific alternative method for the detection of tumors of the mutator phenotype, and it could be performed by histopathology laboratories as a routine diagnostic test (Tangjitgamol et al, 2017).

The present study investigated the immunohistochemical expression of mismatch repair proteins (MLH1 and MSH2) in EEC; abnormal MMR proteins (MMRP) expression was detected in 29 (36.3%) of the included cases. Previous reports investigating the expression of MMR proteins using IHC have shown that approximately 16% to 45% of endometrial cancer had MMRP deficient status (Grzankowski et al, 2012 and Kato et al, 2015). In a study by Long et al, 2014, approximately 23.7% of EC patients showed abnormal expression of MMRP by IHC, also, Buchanan et al, 2014 reported a rate of IHC abnormality in 29% of their cases. The different proportions encountered between various reports may be due to contribution of other features: for example, age, history of other cancers in individuals and cancers in the family which are associated with higher genetic risk, histopathological tumor types and grades of differentiation, and even screening techniques used. There was a similarity in the frequency of MMRP deficient status in the present study and the previous reports, suggesting no ethnic difference of frequency in MMRP among the studied endometrial cancers.

In the current work, the percentage of MMRP deficient tumors was associated significantly with young aged patients (<60) as p-value =0.001. Similar results were observed by Shikama *et al*, 2016 and Tangjitgamol *et al*, 2017; who reported increased rates of MMRP defects among young EC patients. In contrast to their data, Kim *et al*, 2018 demonstrated that

MMRP deficiency was significantly associated with postmenopausal status. Ring *et al*, 2013 and Ruiz *et al*, 2014 found no significant association between age and MMRP defect. The great differences encountered between various reports and the current studymay be explained by including other histopathological tumor variants.

Concerning the relationship of MMRP and other clinicopathological features; the current study observed significant or highly significant results with inverse relationship; regarding both tumor grade and stage. Abnormal MMRP is characterized by a high proportion of poorly differentiated tumors and advanced stage at diagnosis; regarding grading of EEC, MMRP defect increase in frequencies with increasing grades as follows 7.1% vs. 24.4% vs. 81.0% in grade I, II and III, respectively, P<0.001*. myometrial Regarding invasion and lymphovascular invasion, there was no significant relation between MMR status and them. Previous studies reported that the MMRP defect EC had more aggressive features as grade III cancer, deep myometrial invasion, more frequent LVI, and more advanced stage (Ring et al, 2013 and Shia et al, 2013). A close study to the current work done by An et al, 2007, which included only the endometrioid subtype, showed an increase in the frequencies of MSIhigh phenotype in higher histologic grade (13% vs. 21% vs. 50% in histologic grade I, II, and III, respectively. The MSI-high phenotype was related to the presence of lymphovascular invasion, deep myometrial invasion, and the higher clinical stages. Hashmi et al, 2019, reported that MMRP defect was related to high FIGO stage, but no relation with tumor grade. Another study by Tangjitgamol et al, 2017 found that early stage, more endometrioid histology, and lower grade tumor were associated with MMRP deficiency. Kim et al, 2018 pointed to a contradictory data as they reported that MMRP defect was associated with a higher histologic grade (G2-3), yet a lower FIGO stage (I-II).On the other hand, Ruiz et al, 2014 did not find a correlation between MMRP and histopathological grade, myometrial invasion, lymphovascular invasion or clinical stage.

A significance of MSI testing is the therapeutic benefit of various targeted therapies (including

the recent era of anti–PDL therapy) in MSI associated endometrial cancers. Role of immune therapy is increasing in many human cancers which express PDL1. It has been proposed that MSI associated endometrial cancers have a better response to anti–PDL therapy compared to microsatellite stable endometrial cancers (Howitt *et al*, 2015).

In conclusion, MMR protein defect was associated with the younger age group (<60) years, high grade and advanced-stage tumors of EEC, however more large-scale studies with molecular tests is required to validate these findings and to determine their clinical value.

Conflict of interest

The authors declare that they have no competing interests.

References

- Alvarez T, Miller E, Duska L and Oliva E (2012). Molecular profile of grade 3 endometrioid endometrial carcinoma: is it a type I or type II endometrial carcinoma? *Am J Surg Pathol*, 36(5):753–61.
- An HJ, Kim KI, Kim JY, Shim JY, Kang H, Kim TH, et al (2007). Microsatellite instability in endometrioid type endometrial adenocarcinoma is associated with poor prognostic indicators. *Am J Surg Pathol*, 3(6):846–853.
- Black D, Soslow RA, Levine DA, Tornos C, Chen SC, Hummer AJ, et al (2006). Clinicopathologic significance of defective DNA mismatch repair in endometrial carcinoma. *J Clin Oncol*, 24(11):1745–1753.
- Buchanan DD, Tan YY, Walsh MD, Clendenning M, Metcalf AM, Ferguson K, etal (2014). Tumor mismatch repair immunohistochemistry and DNA MLH1 methylation testing of patients with endometrial cancer diagnosed at age younger than 60 years optimizes triage for population–level germline mismatch repair gene mutation testing. *J Clin Oncol*, 32(2):90-100.
- Coppedè F, Lopomo A, Spisni R and Migliore L (2014). Genetic and epigenetic biomarkers for diagnosis, prognosis and treatment of colorectal cancer. *World J Gastroenterol*, 20(4):943–956.
- Creasman W (2009). Revised FIGO staging for carcinoma of the endometrium. *Int J Gynecol Obstet*, 105(2):109–109.

- De la Chapelle A and Hampel H (2010). Clinical Relevance of Microsatellite Instability in Colorectal Cancer. *J Clin Oncol*, 28(20):3380– 3387.
- Ferlay J, Colombet M, Soerjomataram I, Mathers C, Parkin DM, Piñeros M, et al (2019). Estimating the global cancer incidence and mortality in 2018: GLOBOCAN sources and methods. Int J Cancer, 144 (8):1941–1953.
- Goodfellow PJ, Billingsley CC, Lankes HA, Ali S, Cohn DE, Broaddus RJ, et al (2015). Combined microsatellite instability, MLH1 methylation analysis, and immunohistochemistry for Lynch syndrome screening in endometrial cancers from GOG210: an NRG Oncology and Gynecologic Oncology Group study. J Clin Oncol,33(36):4301–8.
- Grzankowski KS, Shimizu DM, Kimata C, Black M and Terada KY (2012). Clinical and pathologic features of young endometrial cancer patients with loss of mismatch repair expression. *Gynecol Oncol*, 126(3):408–412.
- Hashmi AA, Hussain ZF, Qadri A, Irfan M, Ramzan S, Faridi N, et al (2018). Androgen receptor expression in endometrial carcinoma and its correlation with clinicopathologic features. *BMC research notes*, 11(1):289–293.
- Hashmi AA, Mudassir G, Hashmi RN, Irfan M, Asif H, Khan EY, et al (2019). Microsatellite instability in endometrial carcinoma by immunohistochemistry, association with clinical and histopathologic parameters. *APJCP*, 20(9):2601–2606.
- Hegde M, Ferber M, Mao R, Samowitz W, Ganguly A, and Working Group of the American College of Medical Genetics. (2014). Genomics (ACMG) Laboratory Quality Assurance Committee. ACMG technical standards and guidelines for genetic testing for inherited colorectal cancer (Lynch syndrome, familial adenomatous polyposis, and MYH–associated polyposis). *Genet Med*, 16(1):101–116.
- Howitt BE, Shukla SA, Sholl LM, Ritterhouse LL, Watkins JC, Rodig S, et al (2015). Association of polymerase e-mutated and microsatellite-instable endometrial cancers with neoantigen load, number of tumorinfiltrating lymphocytes, and expression of PD-1 and PD-L1. JAMA Oncol, 1(9):1319-23.
- Kato M, Takano M, Miyamoto M, Sasaki N, Goto T, Tsuda H, et al (2015). DNA mismatch repair– related protein loss as a prognostic factor in endometrial cancers. *J Gynecol Oncol*, 26(1):40–45.
- Kim J, Kong J, Yang W, Cho H, Chay D, Lee B, et al (2018). DNA mismatch repair protein

immunohistochemistry and MLH1 promotor methylation testing for practical molecular classification and the prediction of prognosis in endometrial cancer. *Cancers*, 10(9):279-293.

- Köbel M, Tessier–Cloutier B, Leo J, Hoang LN, Gilks CB, Soslow RA, et al (2017). Frequent mismatch repair protein deficiency in mixed endometrioid and clear cell carcinoma of the endometrium. Int J Gynecol Pathol, 36(6):555–561.
- Kurman RJ, International Agency for Research on Cancer, World Health Organization (2014). WHO classification of tumours of female reproductive organs. World Health Organization classification of tumours, 4th edn. International Agency for Research on Cancer, Lyon
- Long Q, Peng Y, Tang Z and Wu C (2014). Role of endometrial cancer abnormal MMR protein in screening Lynch–syndrome families. *Int J Clin Exp Pathol*, 7(10):7297–303.
- McAlpine J, Leon-Castillo A and Bosse T (2018): The rise of a novel classification system for endometrial carcinoma; integration of molecular subclasses. J Pathol, 244(5):538-49.
- Okoye EI, Bruegl AS, Fellman B, Luthra R and Broaddus RR (2016). Defective DNA mismatch repair influences expression of endometrial carcinoma biomarkers. *Int J Gynecol Pathol*, 35(1):8–15.
- Perea J, Rueda D, Canal A, Rodríguez Y, Álvaro E, Osorio I, et al. (2014): Age at Onset Should Be a Major Criterion for Subclassification of Colorectal Cancer. J Mol Diag, 16(1):116– 126.
- Rajagopalan H, Nowak MA, Vogelstein B and Lengauer C (2003). The significance of unstable chromosomes in colorectal cancer. *Nat Rev cancer*, 3(9):695–701.

- Ring KL, Connor EV, Atkins KA, Ricketts W, Kashlan B and Modesitt SC (2013). Women 50 years or younger with endometrial cancer: the argument for universal mismatch repair screening and potential for targeted therapeutics. *Int J Gynecol Pathol*, 23(5):853– 860.
- Ritterhouse LL and Howitt BE (2016). Molecular pathology: predictive, prognostic, and diagnostic markers in uterine tumors. *Surg Pathol Clin*, 9(3):405–426.
- Ruiz I, Martín–Arruti M, Lopez–Lopez E and Garcia– Orad A (2014). Lack of association between deficient mismatch repair expression and outcome in endometrial carcinomas of the endometrioid type. *Gynecol Oncol*,134(1): 20–23.
- Shia J, Holck S, DePetris G, Greenson JK and Klimstra DS (2013). Lynch syndrome–associated neoplasms: a discussion on histopathology and immunohistochemistry. *Fam Cancer*, 12(2):241–260.
- Shikama A, Minaguchi T, Matsumoto K, Akiyama– Abe A, Nakamura Y, Michikami H, et al (2016). Clinicopathologic implications of DNA mismatch repair status in endometrial carcinomas. *Gynecol Oncol*, 140(2):226–233.
- Tangjitgamol S, KittisiamT and Tanvanich S (2017). Prevalence and prognostic role of mismatch repair gene defect in endometrial cancer patients. *Tumour Biol*, 39(9):1–10.
- Tian H, Gao Z, Li H, Zhang B, Wang G, Zhang Q, et al (2015), "DNA damage response – A doubleedged sword in cancer prevention and cancer therapy", *Cancer Lett*, 358(1):8–16.
- Wong JWH, Vierkoetter KR, Kagami LAT, Shimizu DM and Terada KY (2016). Molecular pathogenesis of endometrial intraepithelial neoplasia: Precursor to endometrial cancers. *Gynecol Oncol*, 141(1):69-70.

Egyptian Association for Cancer Research (EACR)

http://eacr.tanta.edu.eg/

EACR is an NGO society that was declared by the Ministry of Social Solidarity (Egypt) No. 1938 in 19/11/2014 based on the initiative of Prof. Mohamed Labib Salem, the current Chairman of EACR. EACR aims primarily to assist researchers, in particular young researchers in the field of cancer research through workshops, seminars and conferences. Its first international annual conference entitled "Anti-Cancer Drug Discovery" was successfully organized in April 2019 (http://acdd.tanta.edu.eg). Additionally, EACR aims to raise the awareness of the society about the importance of scientific research in the field of cancer research in prediction, early diagnosis and treatment of cancer. EACR is also keen to outreach the scientific community with periodicals and news on cancer research including peer-reviewed scientific journals for the publication of cutting-edge research. The official scientific journal of EACR is "International Journal of Cancer and biomedical Research (IJCBR: https://jcbr.journals.ekb.eg) was successfully issued in 2017 and has been sponsored by the Egyptian Knowledge Bank (EKB: www.ekb.eg).

EACR Chairman, Prof. Mohamed Labib Salem, PhD Professor of Immunology Faculty of Science, Tanta Universiy, Egypt

International Journal of Cancer & Biomedical Research (IJCBR) Online ISSN 2682-2628

Editor-in-Chief

Mohamed Labib Salem, PhD Tanta University, Egypt

Managing Editor

Nehal Elmashad, MD Tanta University, Egypt Nabil Mohy Eldin, PhD

Kafrelsheikh University, Egypt Doaa Al-Ghareeb, PhD

Alexandria University, Egypt Abdel-Aziz Zidan, PhD

Damanhour University, Egypt Wesam Meshrif, PhD

Tanta University, Egypt Rasha Eraky, MD Tanta University, Egypt

Associate Editor

Hesham Tawfik Tanta University, Egypt

Mostafa El-Sheekh

Tanta University, Egypt Yousry Albolkiny, PhD

Tanta University, Egypt Gamal Badr

Assuit University, Egypt

Elsayed Salim Tanta University, Egypt

Essam Elshiekh Tanta Cancer Center, Egypt

Editorial Board

Alberto Montero Taussig Cancer Center, Cleveland, USA

Marcela Diaz Cleveland Clinic Foundation, USA

Yi Zhang Zhengzhou University, China

Shengdian Wang Chinese Academy of Sciences, China

Faris Alenzi Prince Sattam bin Abdulaziz University, KSA

Mark Robunstein Medical University of South Carolina. USA

Mamdooh Ghoneum, DSc Charles Drew University of Medicine & Science, USA Natarajan Muthusamy, DVM The Ohio State University, USA

Hideki Kasuya MD, PhD, FACS

Nagoya University, Japan Sherif El-Khamisy, MD Sheffield University, UK

Mohamed Abou-El-Enein, MD

Charité Universitätsmedizin Berlin, Germany

Alaa Eldin Almostafa, MD McGill University, Canada

Amr Amin United Arab Emirates University, UAE

AbdelRahman Zekri National Cancer Institute, Egypt

Mohamed Attia, MD Tanta University, Egypt

Mohamed Elshanshory, MD Tanta University, Egypt

Hussein Khamis Alexandria University, Egypt

Magdy Mahfouz Kafr Elsheikh University, Egypt

Ehab Elbedewey Tanta University, Egypt

Abeer Badr Cairo University, Egypt

Nadia Hamdy, PharmD Ain Shams University, Egypt

Ibrahim El-Sayed Menoufia University, Egypt

Tarek Aboul-Fadl, PharmD Assiut University, Egypt

Mohamed Noureldin Banaha University, Egypt

Haiam Abou Elela National Institute of Oceanography and Fisherie, Egypt

Sameh Ali, MD Nationa Liver Institute, Egypt

Maha EL-Demellawi City for Scientific Research & Technology Applications, Egypt

Desouky A Abd-El-Haleem City for Scientific Research & Technology Applications, Egypt Ashraf Tabll

National Research Center, Egypt Wael Lotfy, MD Alexandria University, Egypt Olfat Gadallah, MD

Tanta University, Egypt Nahla Shoukry Suez University, Egypt

Medhat Eldenary Tanta University, Egypt

Nagla Sarhan, MD Tanta University, Egypt

Naglaa Fathy, MD Zagazik University, Egypt

Azza Hasan Mohamed Menufia University, Egypt

Nanees Gamal Eldin Tanta University, Egypt

Mohamed Mansour, UK Sabbah Hammoury Alexandria Ayadi Almostaqbal

Oncology Hospital, Egypt Nehal Aboulfotoh Zewail City for Science and

Technology, Cairo, Egypt Amir Elkhami Galaxo, San Francisco, USA

Rabab Khairat National Research Center, Giza, Egypt

Ahmed Alzohairy Zagazi University, Egypt

Wgady Khalil National Research Center, Egypt

Sayed Bakry Alazhar University, Egypt

Mohamed Ghanem, MD Kafr Elshikh University, Egypt

Mohamed Salama, MD Mansoura University, Egypt

Mona Marie, MD Alexandria University, Egypt

For more information, contact

Hamdi Kandil Tanta University, Egypt Email: Ijcbr100@gmail.com